

North Charlotte Dental Hygiene Study Club

Oral Pathology Scenario #3



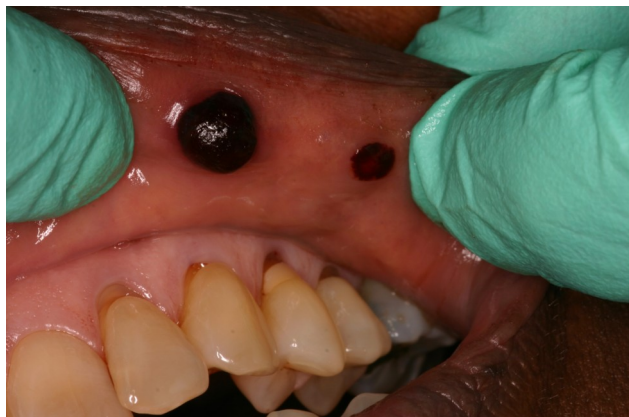

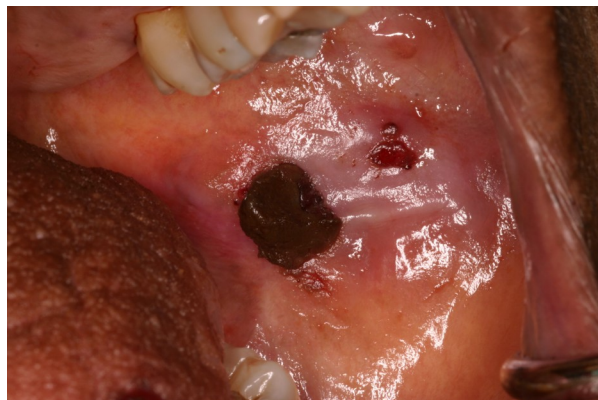

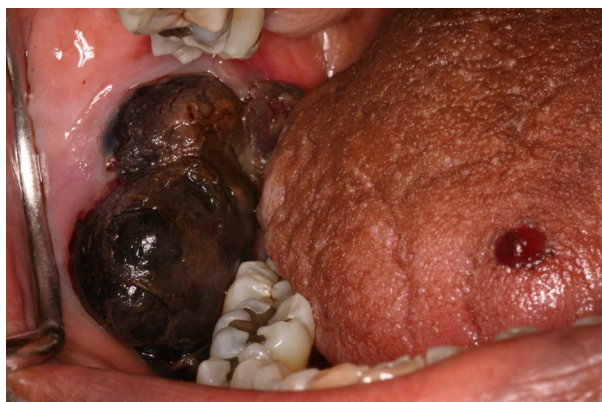

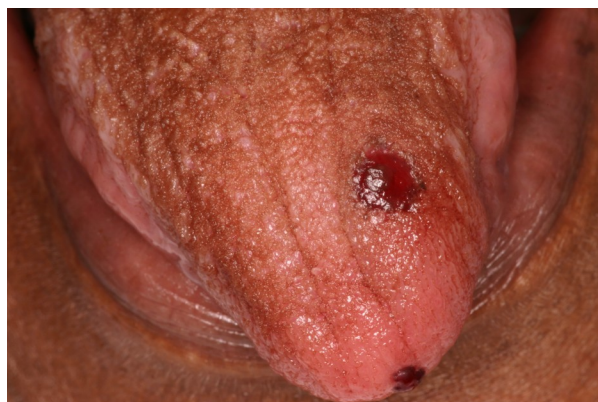

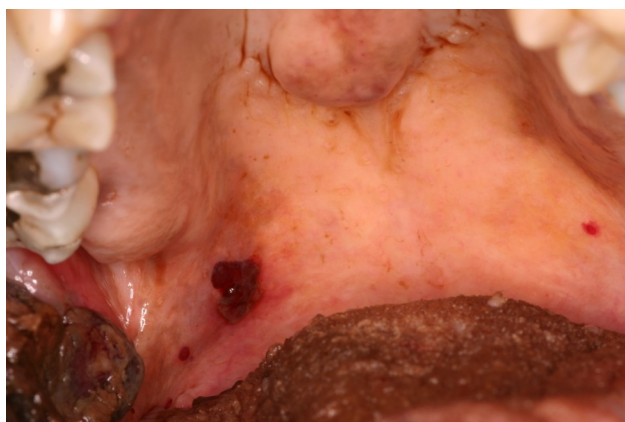

What do you think it is and why? **MULTIPLE MYELOMA.**

Malignancy of Plasma cells that accounts for 50% of all malignancies that involve the bone. Petechial hemorrhages of the skin and oral mucosa are seen if platelet production is affected.

If you have any questions or for more information, you have multiple avenues:

1. Email: drvank@trvperio.com
2. Website: www.trvperio.com
3. Facebook: **North Charlotte Dental Hygiene Study Club**