



**TOLMIE, RASENBERGER
& VAN KESTEREN**

D.D.S., P.A. Periodontics ♦ Implantology

Esthetic Periodontal Therapy



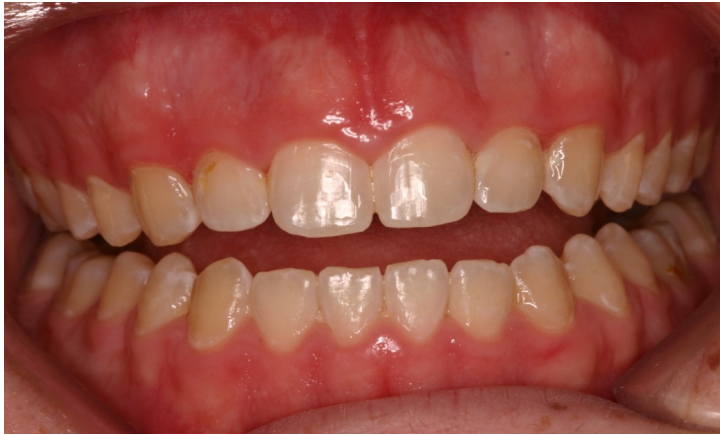

Patient did not like to smile

“Gummy” Smile — showed too much gum tissue when smiling

Excessive gum tissue covered the teeth making them look short

Treatment performed (often in one session) and, with healing, transformed the gummy smile to a very natural and esthetic smile



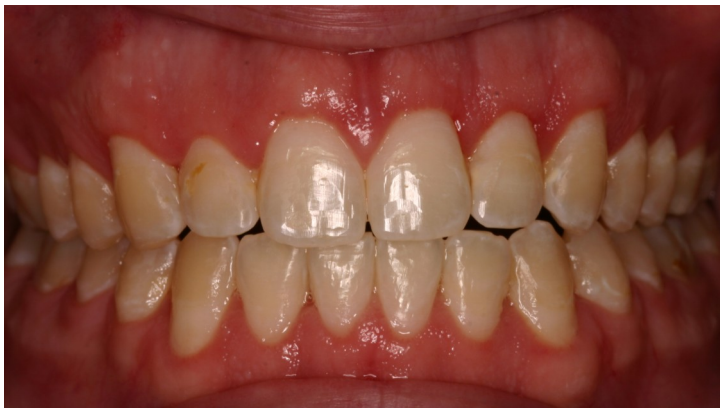

Uncovered 4-6 mm of hidden tooth structure

Natural and esthetic smile achieved in one procedure

Paul Tolmie, D.D.S. Kenneth Rasenberger, D.M.D. Chris van Kesteren, D.D.S.
2315 West Arbors Drive, Ste 100 Charlotte, NC 28262 (704) 549-4991

If you have any questions or for more information, please contact us by phone or by visiting our website www.trvperio.com by using the QR code.

